

1/13

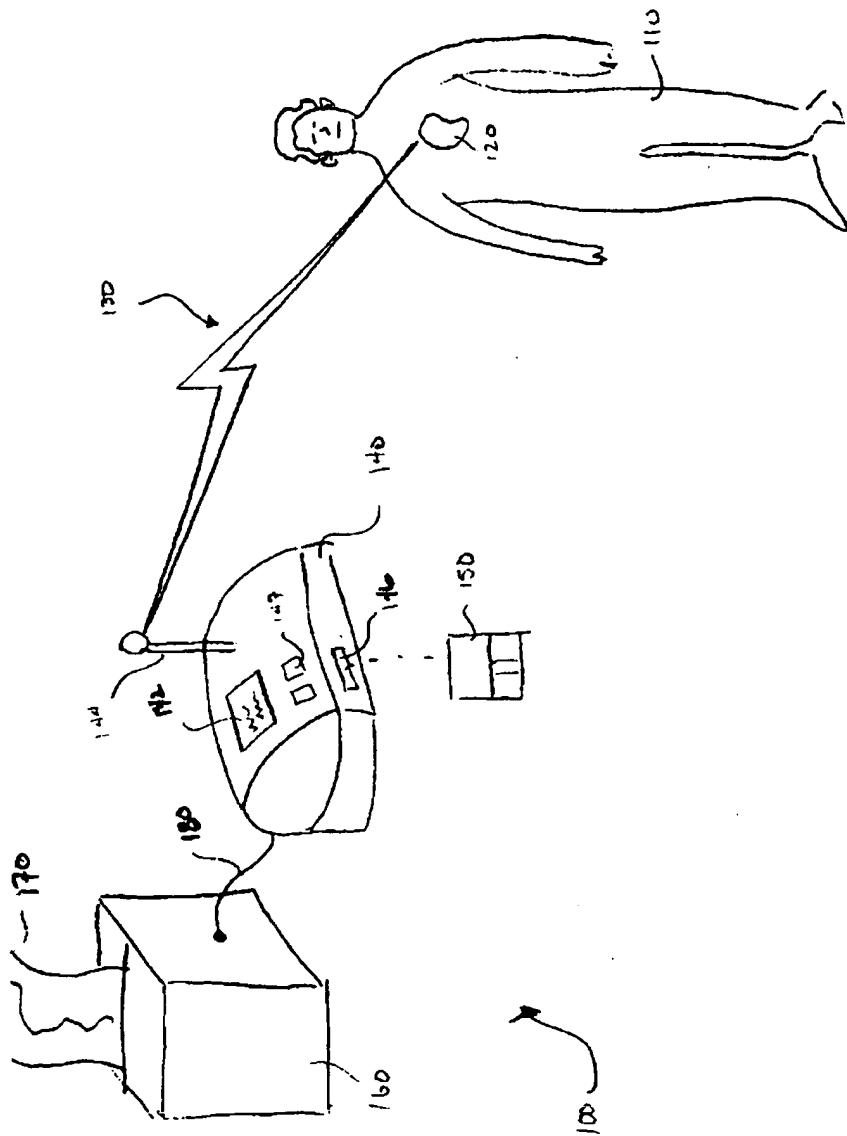

Fig. 1 (Pzor. Acr.)

BEST AVAILABLE COPY

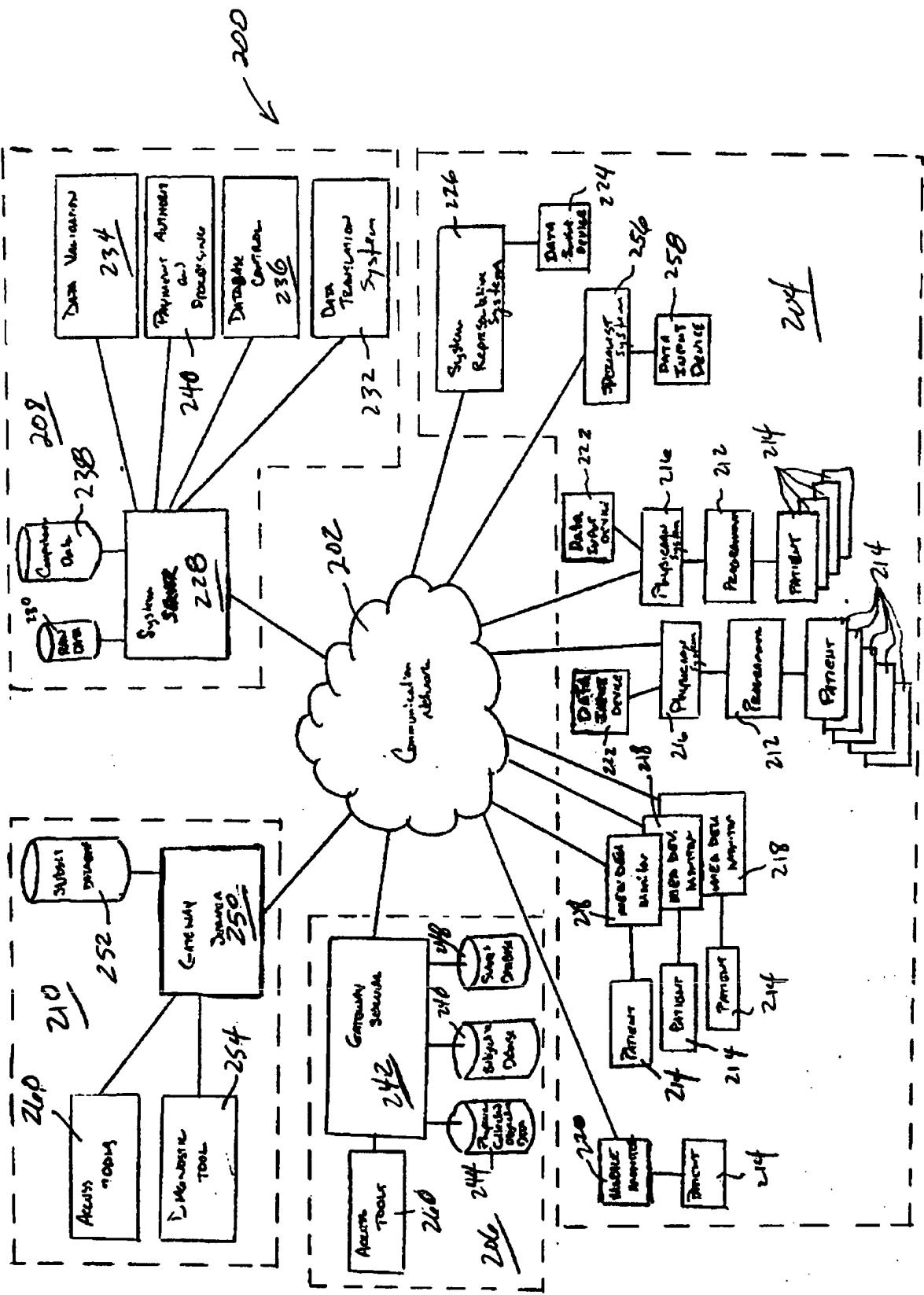

Fig. 2.

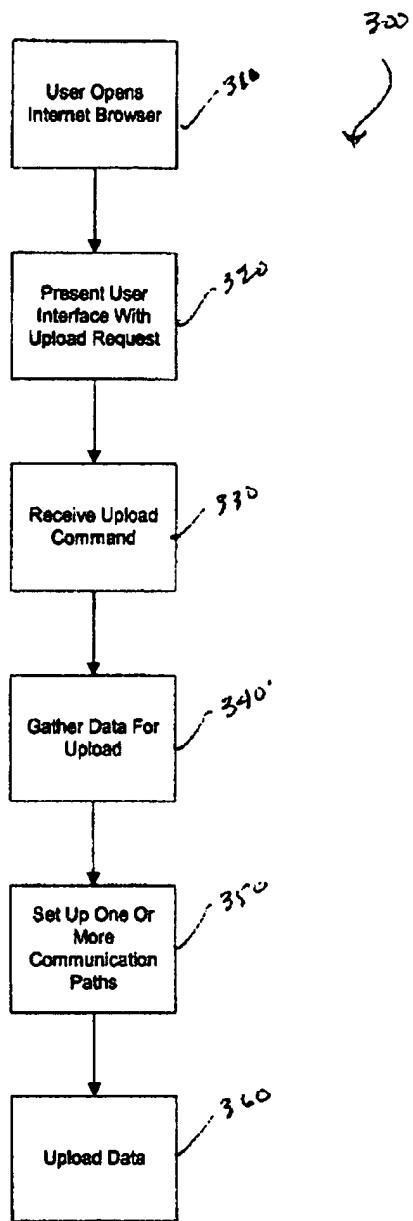

Fig. 3

4/13



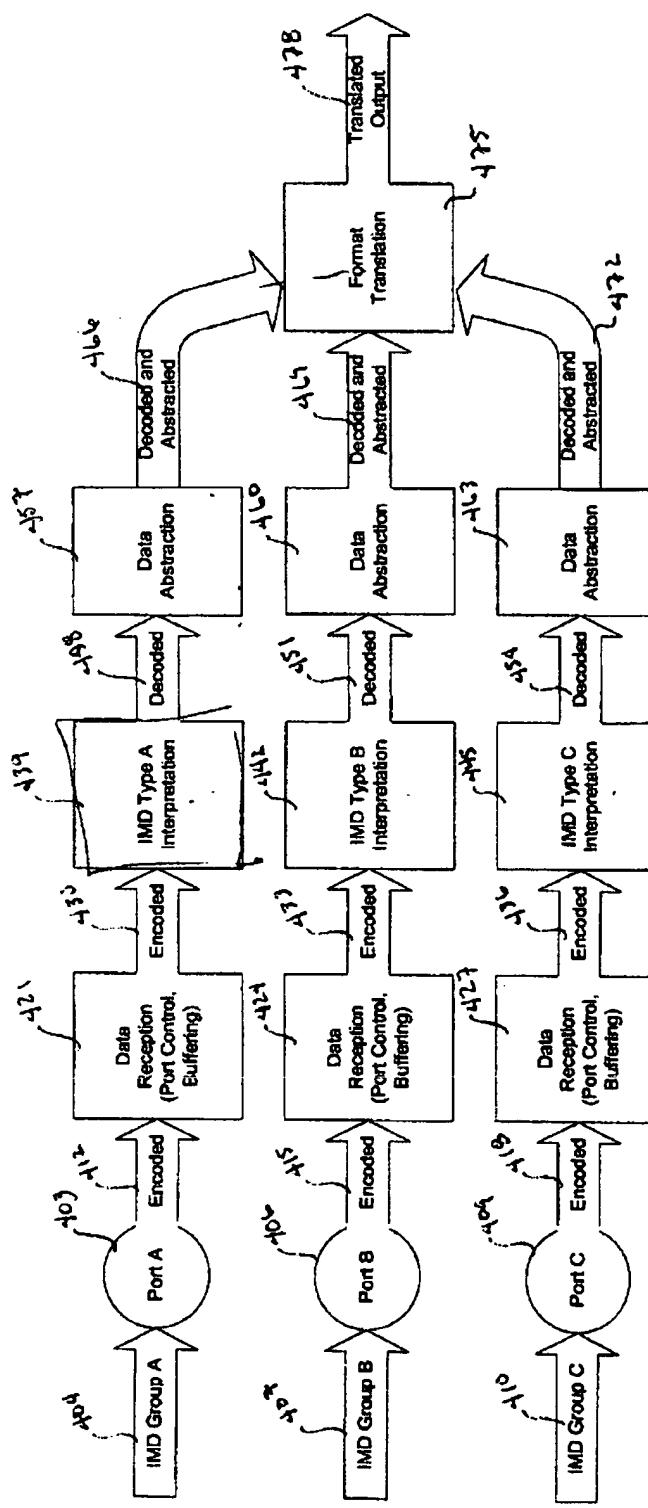

۷

5/13

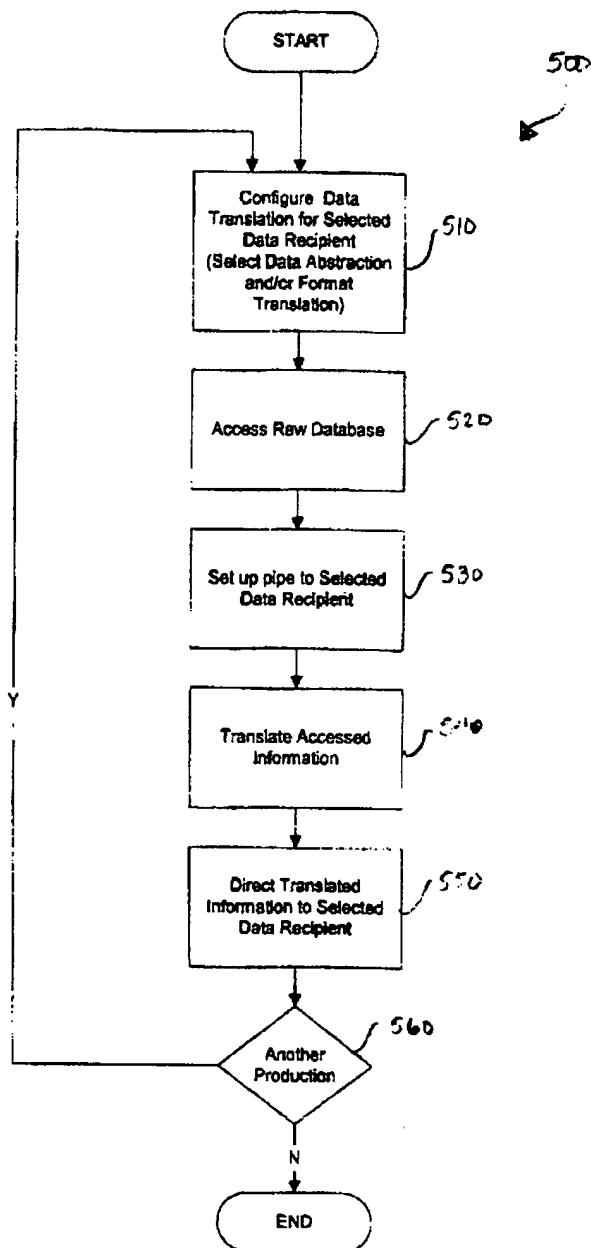

FIG. 5

BEST AVAILABLE COPY

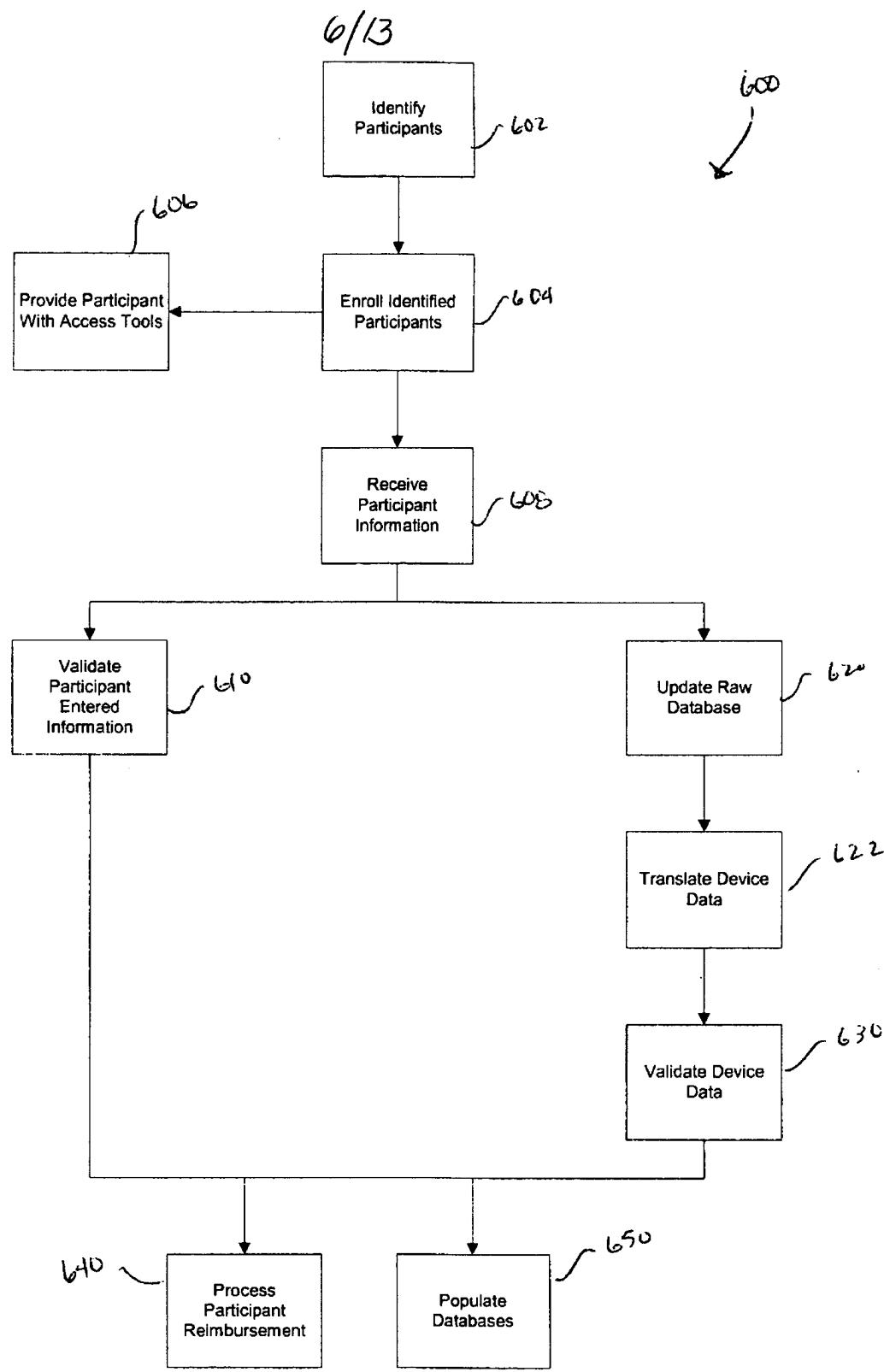

Fig. 6a

BEST AVAILABLE COPY

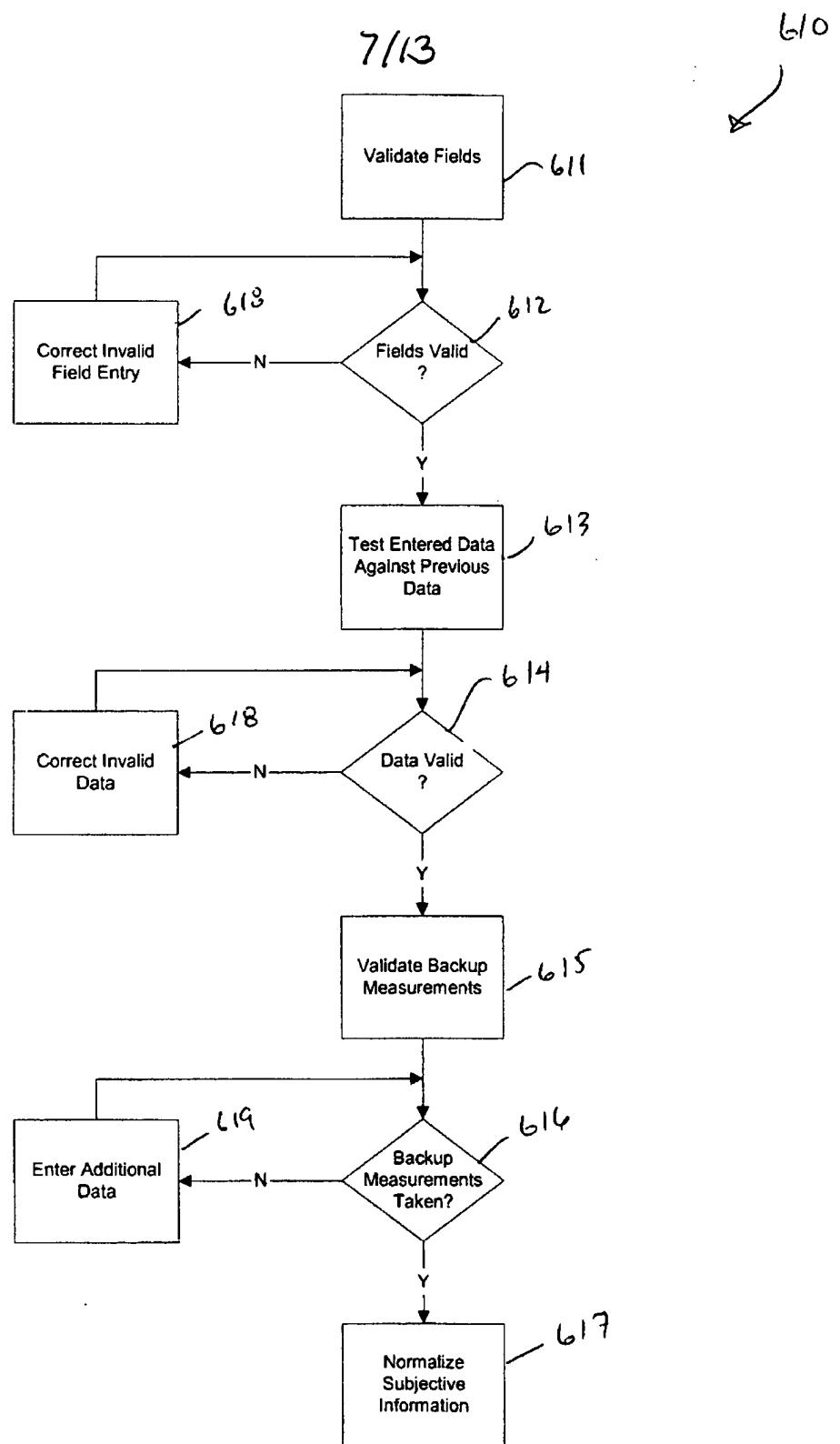

Fig. 6b

BEST AVAILABLE COPY

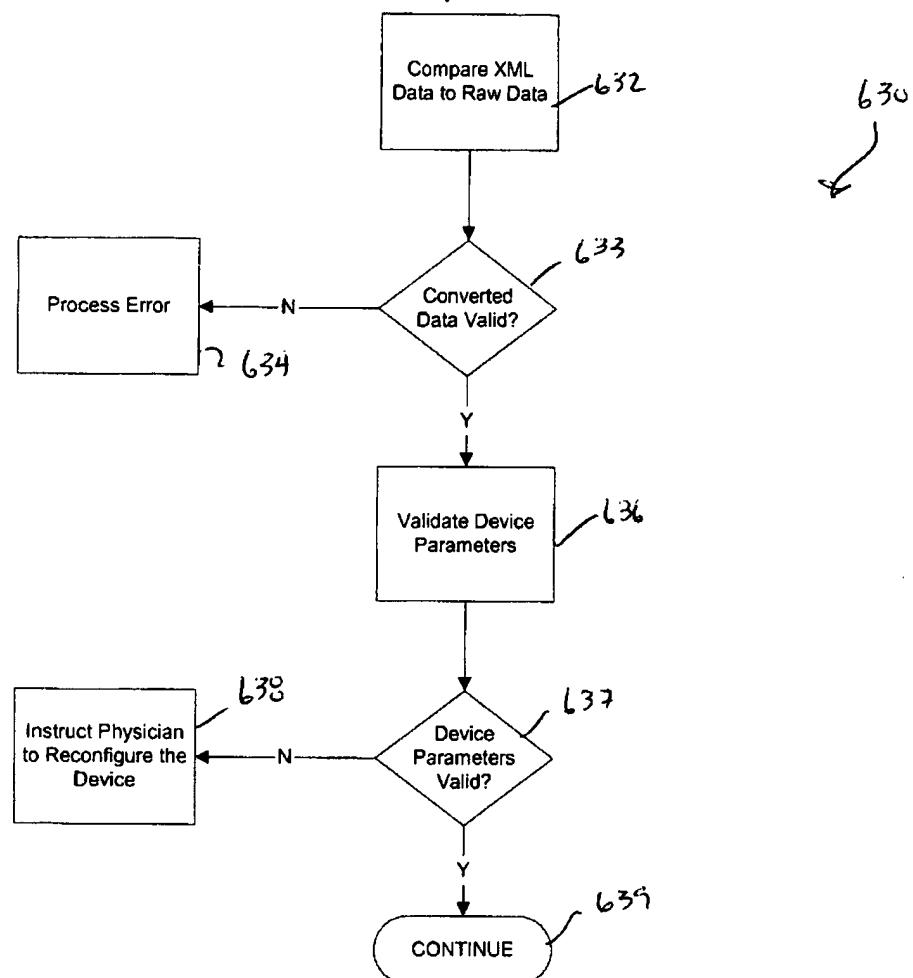

Fig. 6c

9/13

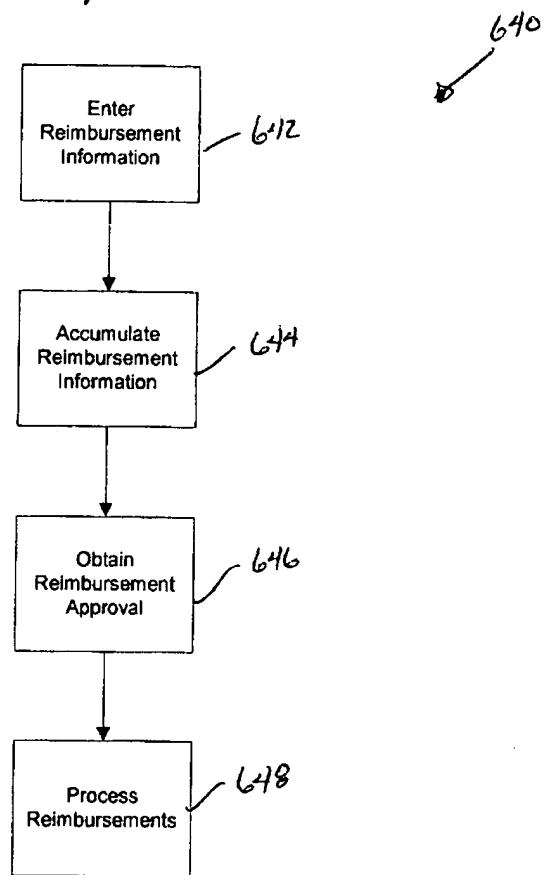

Fig. 6d

BEST AVAILABLE COPY

10/13

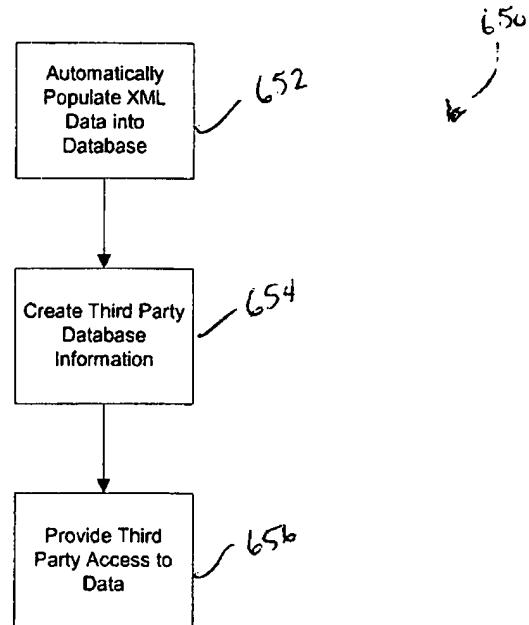

Fig. 6e

BEST AVAILABLE COPY

11/13

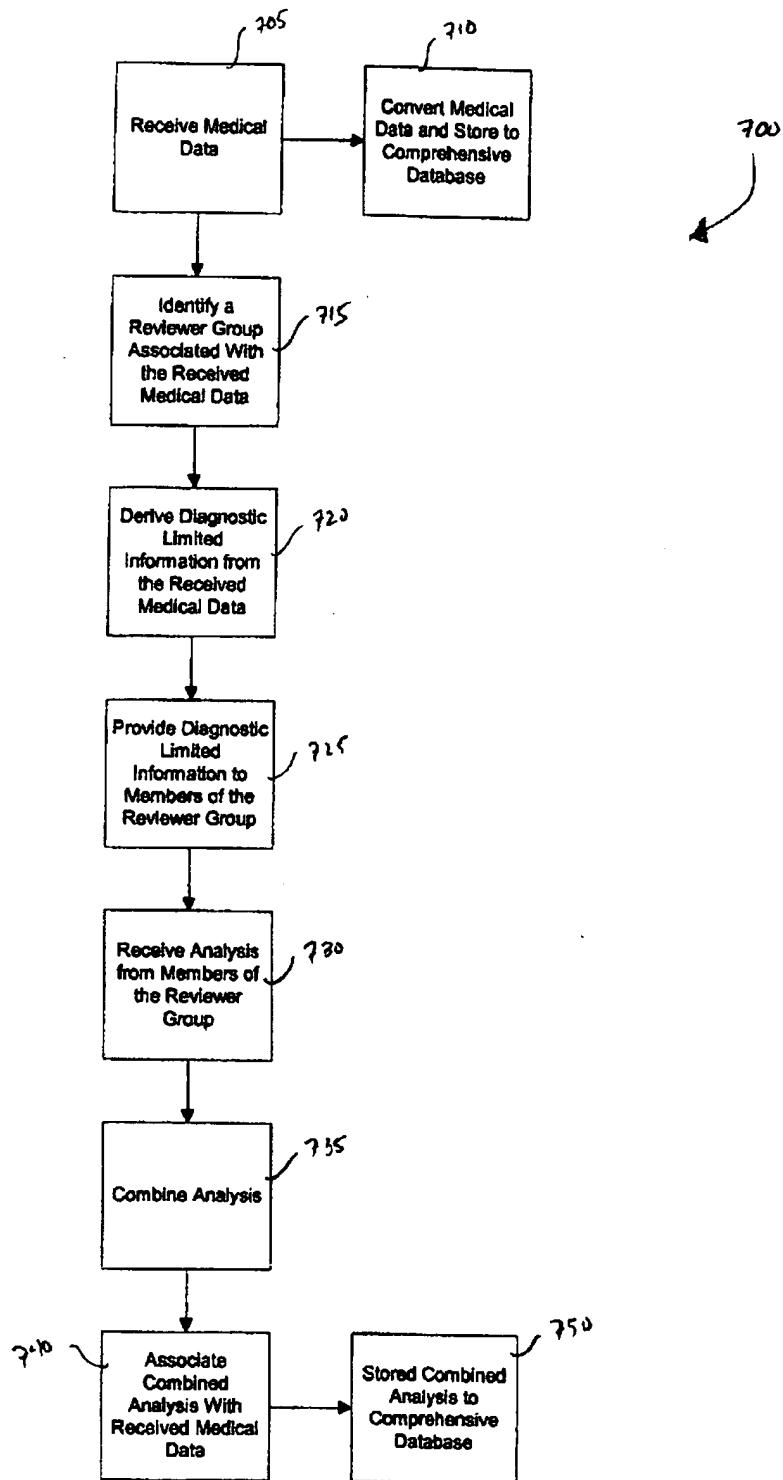

Fig. 7

BEST AVAILABLE COPY

12/13



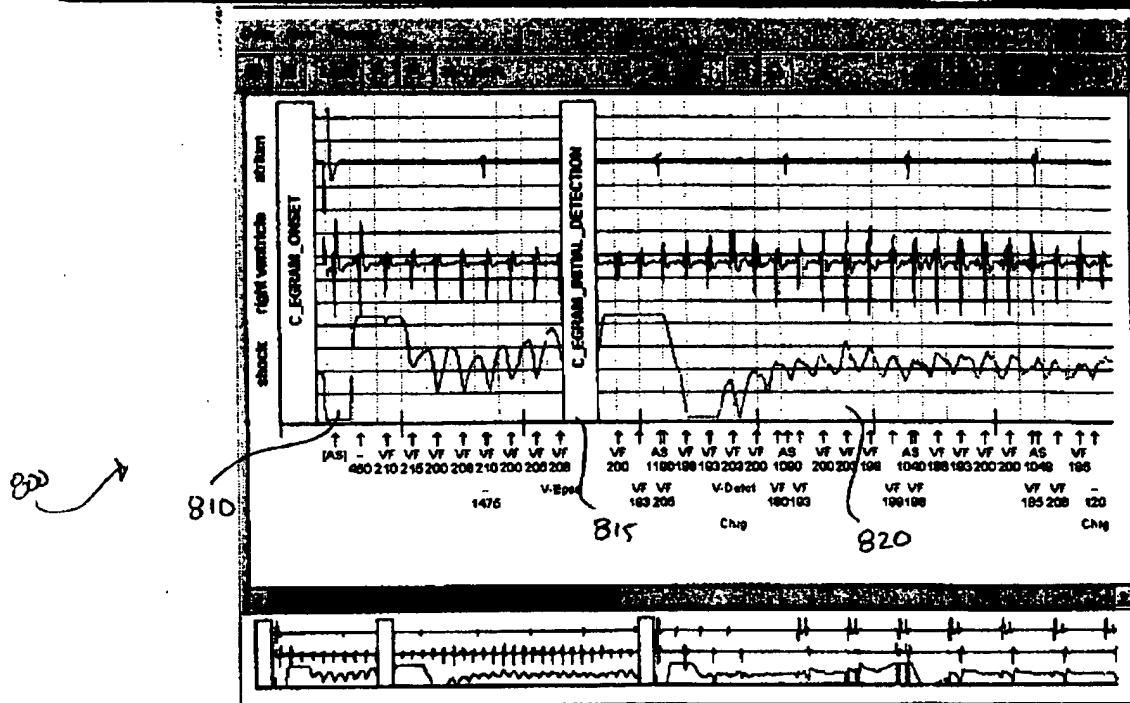

Please classify this EGM as one of the following arrhythmia types:

825 

Notes:

534

835

Fig. 8

BEST AVAILABLE COPY

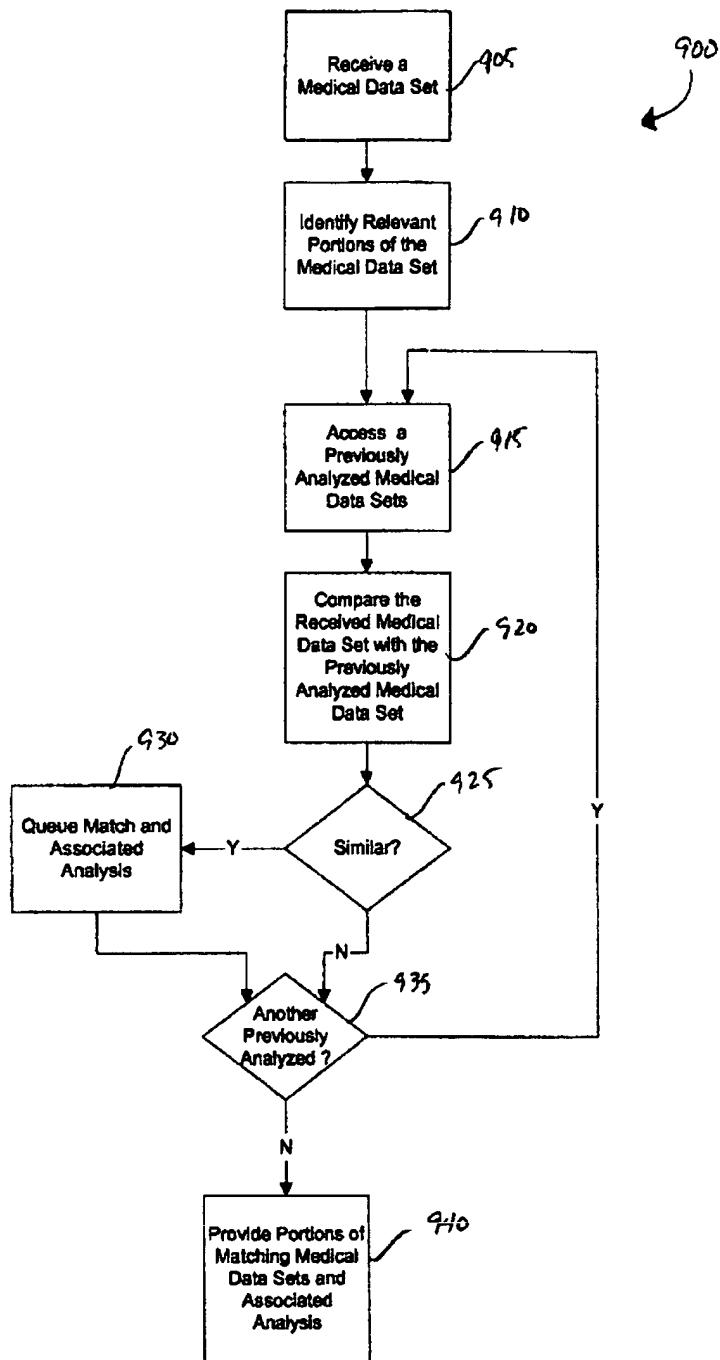

Fig. 9